Fetal Myelomeningocele

NORMAL FETAL DEVELOPMENT



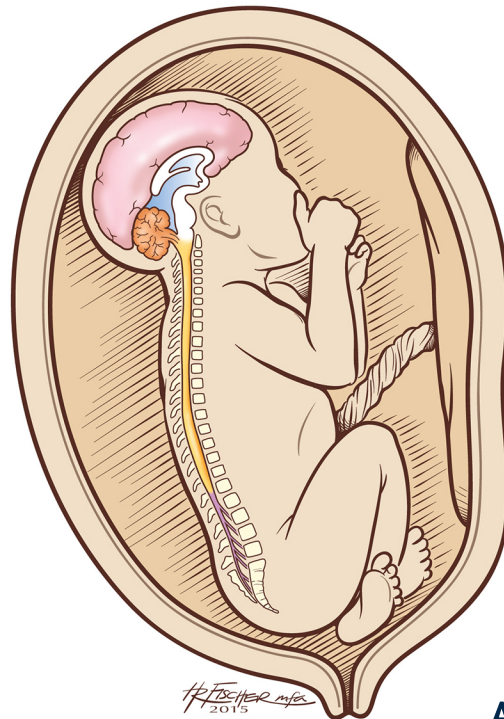

FETAL MYELOMENINGOCELE



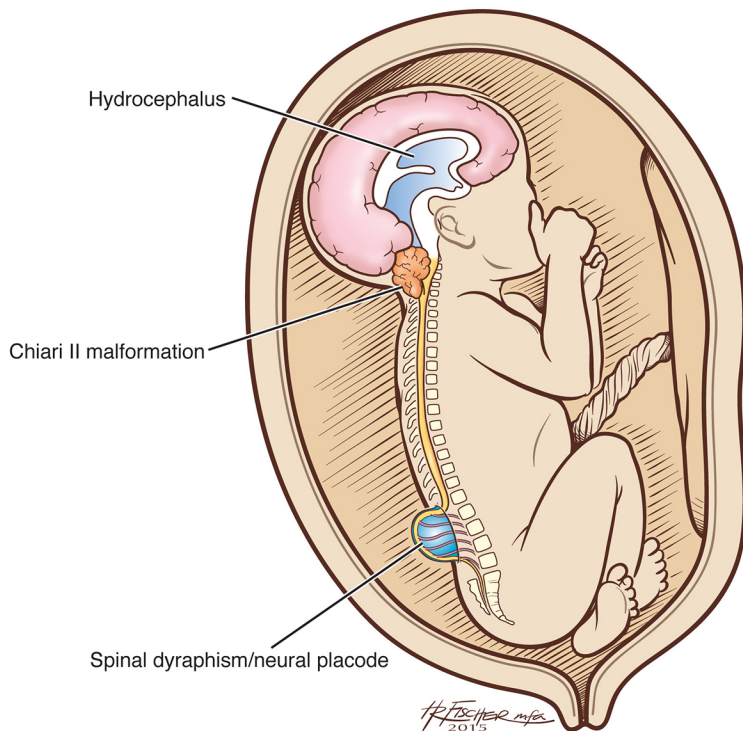

AFTER FETAL SURGICAL INTERVENTION

